

Diagnostic Hysteroscopy

21 March 2017

Dr. A. Veronne Dauvat*
06.06.06.06
University diploma of hysteroscopy



Monique Balin*
Born 26 December 1980



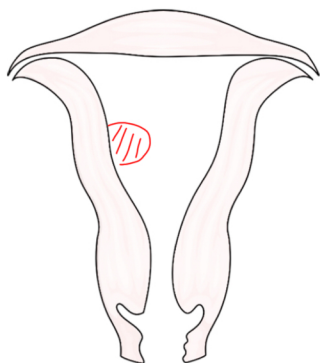

LMP: 09/03/2017
Gestivity: G0
Parity: P0
Treatment: None
Liaison physician: Dr Machout*
Pelvic ultrasound: Polyp
Indication: Infertility report



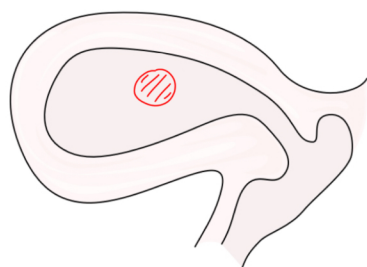

Position of the uterus: Anteverted
Cervix: Normal aspect
Cervical canal: Normal
Cervical path: Straight
Isthmus: Normal
Hysterometry: 7 cm
Right ostium: Seen
Left ostium: Seen
Uterine cavity: Standard sizes and shapes
Endometrium: Normal aspect in relation to the cycle



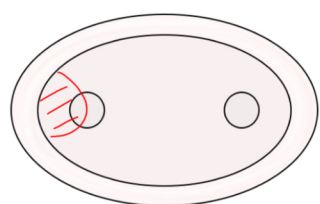

Pathologies: Polyp
Biopsy: Not carried out
Pain: 1
Dilatation: None
Method of anesthesia: Without anesthesia

Conclusion and comments: One polyp to resect in operative hysteroscopy.

Diagnostic Hysteroscopy

21 March 2017

Dr. A. Veronne Dauvat*
06.06.06.06.06
University diploma of hysteroscopy



Monique Balin*
Born 26 December 1980



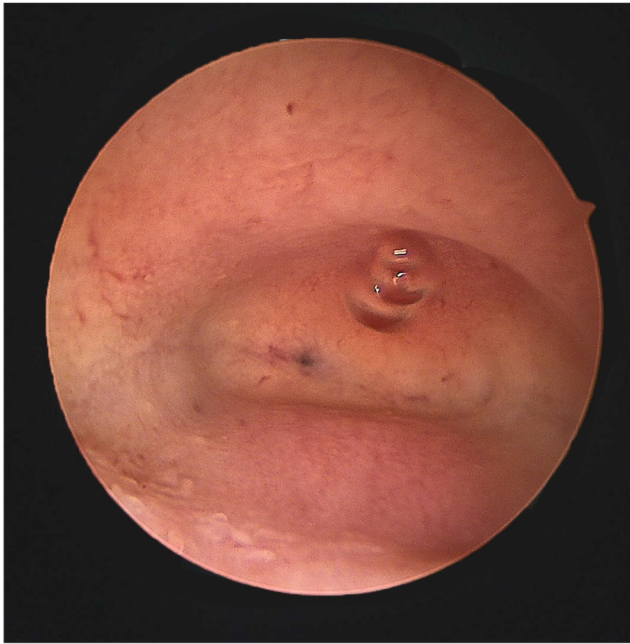

Right ostium



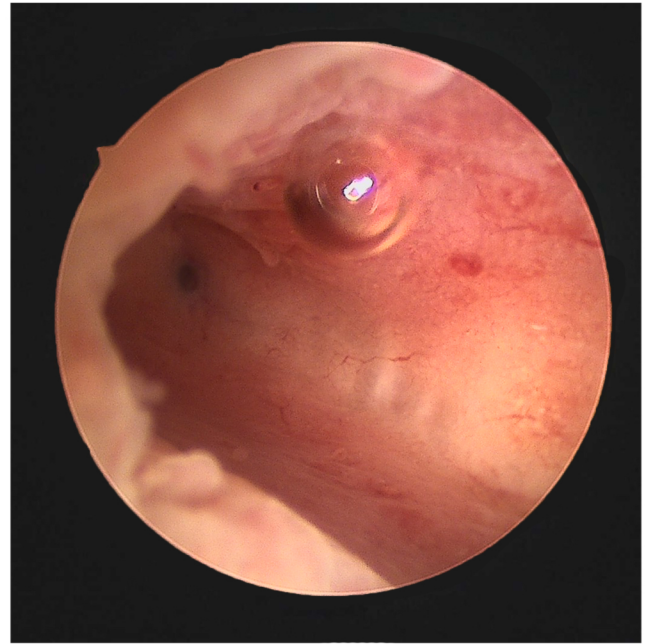

Left ostium



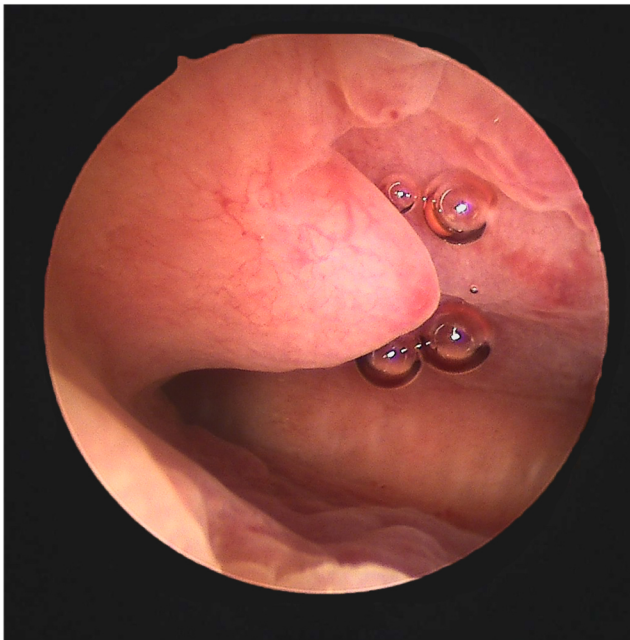

Polyp



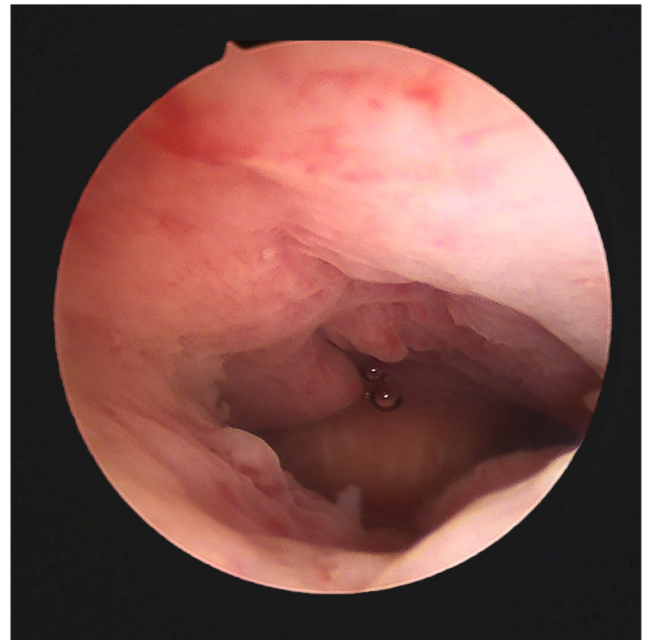

Uterine cavity